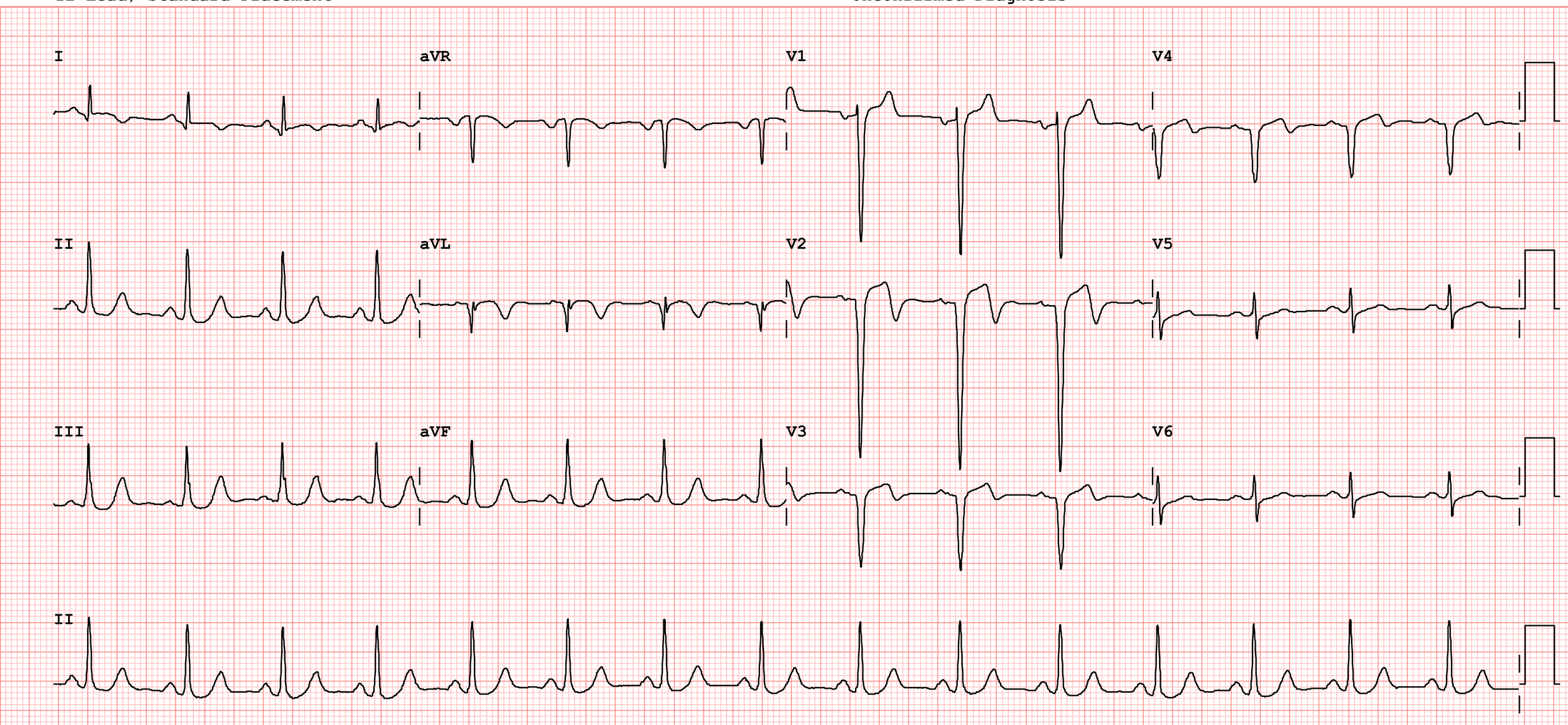
MADHA NAGENDRA 03/12/2021 12:31:26

30 Years Male SRINIVASA HEART CENTRE,HNK,WGL.

Rate	90	. SINUS RHYTHM.....normal P axis, V-rate 50- 99
RR	667	. LEFT ATRIAL ENLARGEMENT.....P, P'>60mS, <-0.15mV V1
PR	141	. PROBABLE ANTEROSEPTAL INFARCT, RECENT.....Q, ST>0.15mV, T neg, V1-V2
QRSD	82	. BASELINE WANDER IN LEAD(S) V1,V4
QT	341	
QTcB	418	
QTcF	390	
--AXIS--		
P	19	
QRS	80	
T	95	

- ABNORMAL ECG -

12 Lead; Standard Placement Unconfirmed Diagnosis



Device: Speed: 25 mm/sec Limb: 10 mm/mV Chest: 10.0 mm/mV F 60~ 0.15-150 Hz 100B CL P?